LIGAMENTOTAXOR

Clinical case, Prof. M. Merle / Kirchbierg Hospital, Luxembourg

Male - 18 years

Fracture at base of index P2, left hand.



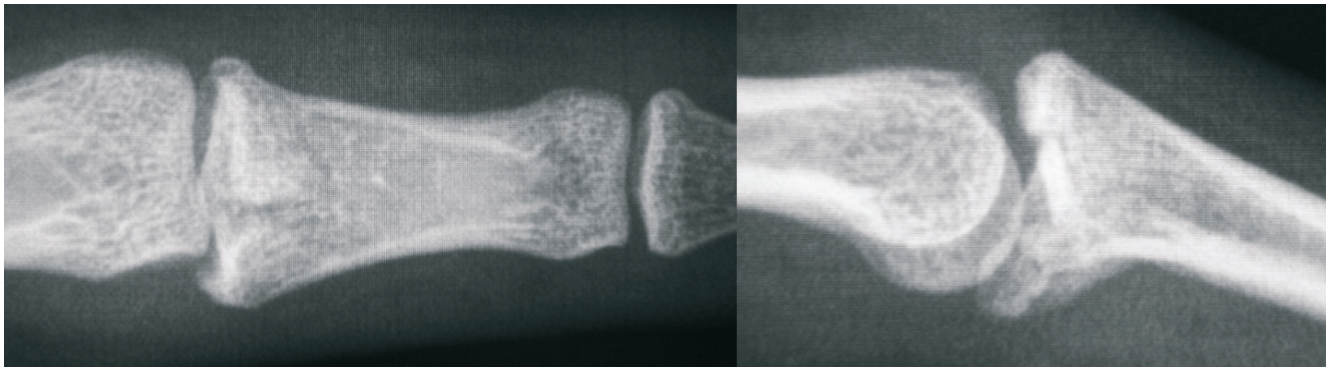

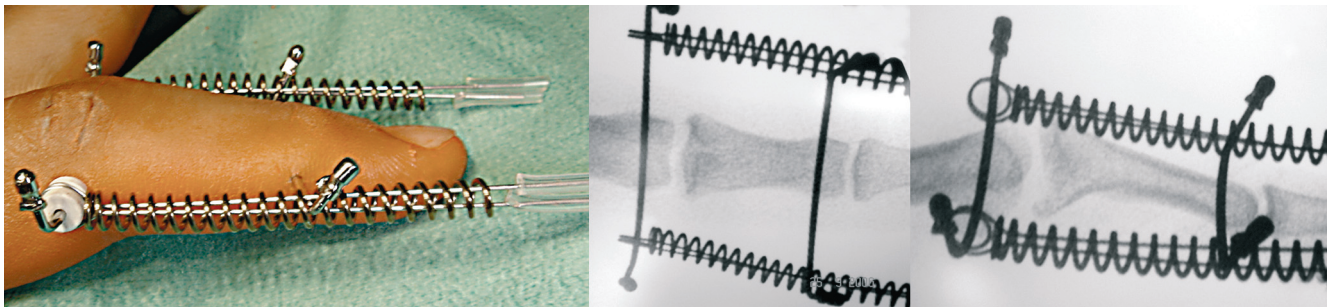

The proximal pin must be positioned in strict alignment with the PIP joint axis of rotation.
Distraction is adjusted to achieve optimal remodelling of base of P2.

Post operative



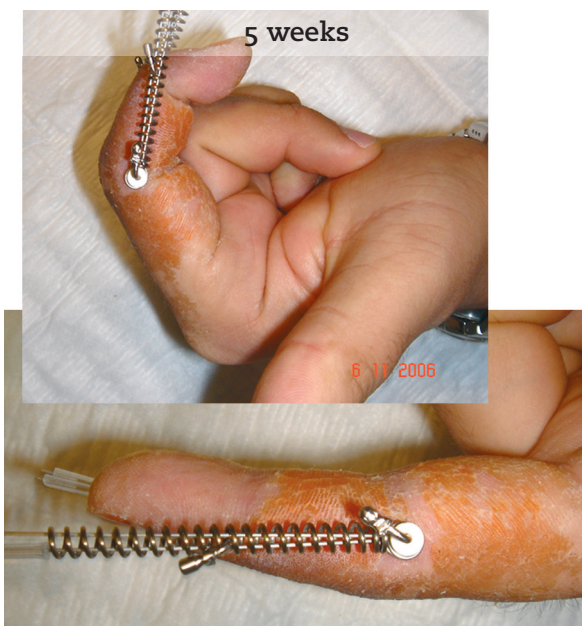

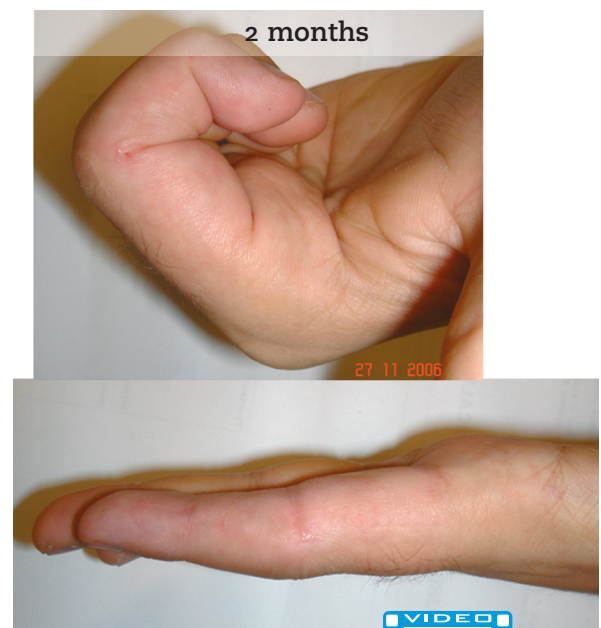

Video at 2 months:



<http://www.arex.fr/QRc.php?c=82>