

LIGAMENTOTAXOR

Clinical case, M. Schoofs, MD / Lille, France

Male - 35 years

With open crush injury to phalanx P2 and severe cutaneous contusion and tissue loss.
No severance of flexor tendon.

Treatment: resection, partial suture, placement of LIGAMENTOTAXOR
and managed wound care.



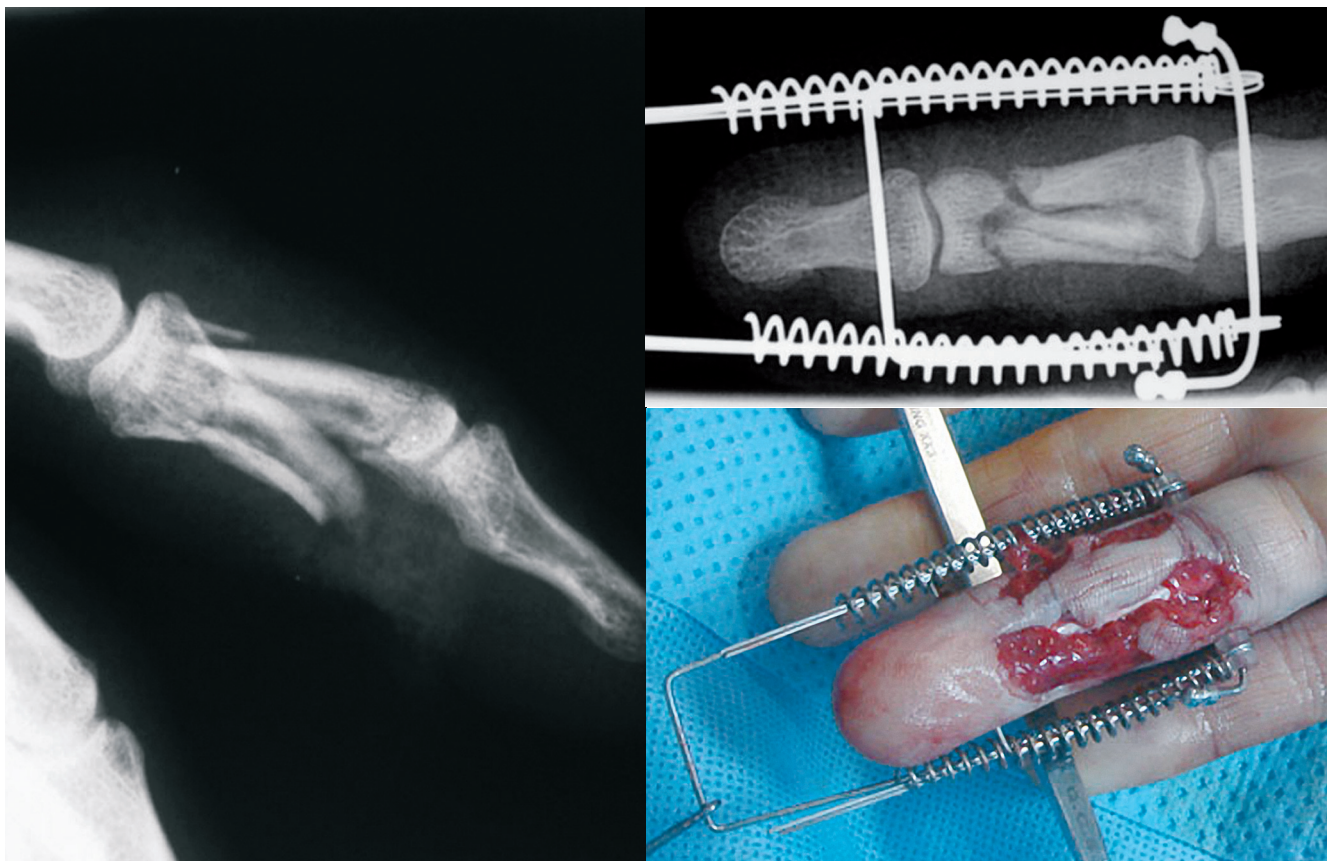

8 weeks, post initial traumatic event



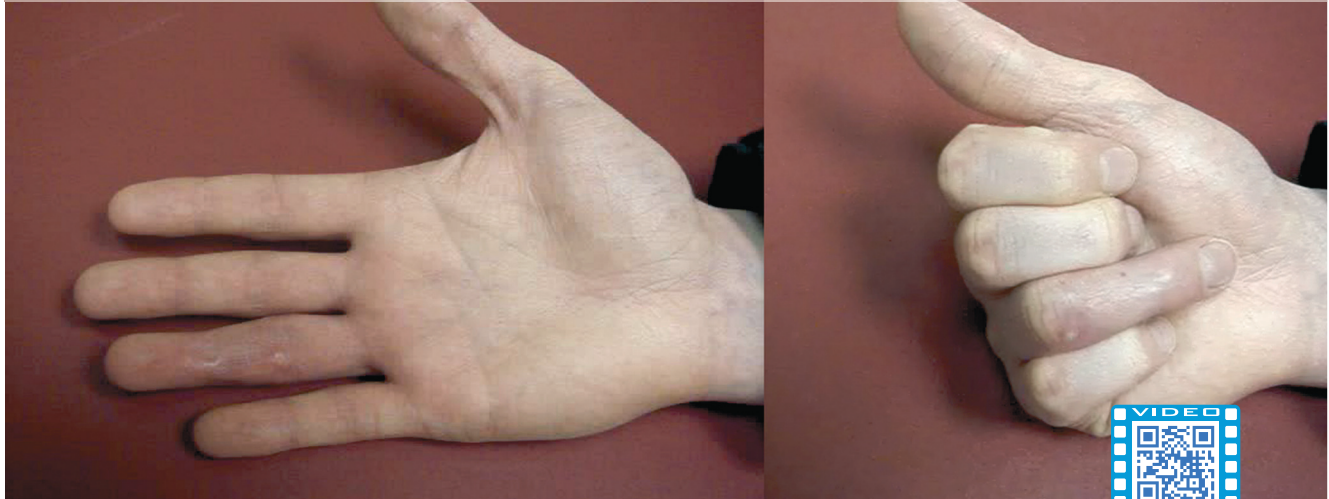

<http://www.arex.fr/QRc.php?c=86>

Création : e-monceaux / Réf. 114 éd.06 - © AREX® - 2019