

LIGAMENTOTAXOR

Clinical case, M. Schoofs, MD / Lille, France

Woman - 44 years

Dorsal wound to left hand caused by lawnmower blade, 4th digit involvement.

Fracture of 4th metacarpal and 1st phalanx.

Comminuted multifragmentary fracture and extensor dilaceration extending to PIP joint, including metacarpo-phalangeal capsule.



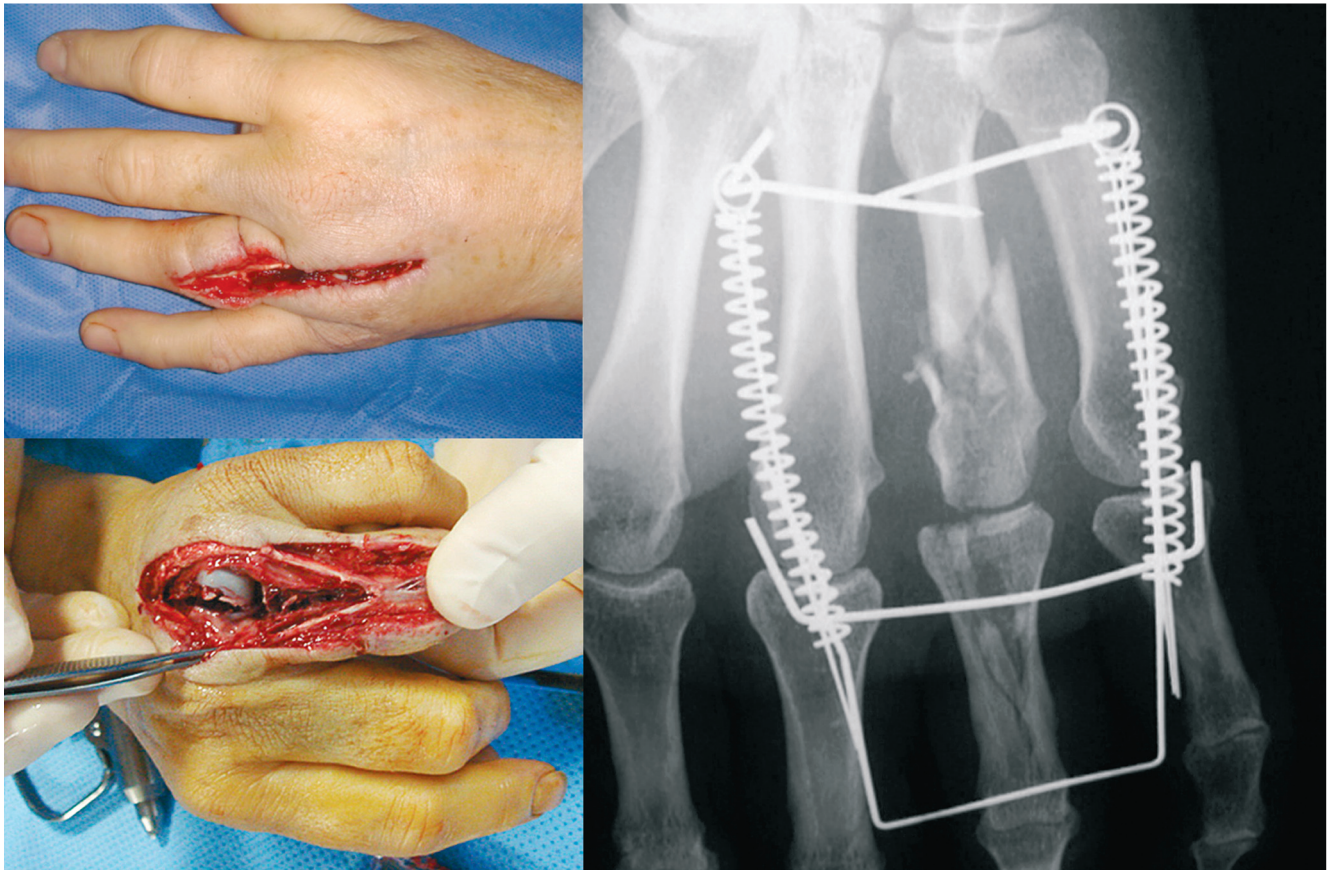

6 months



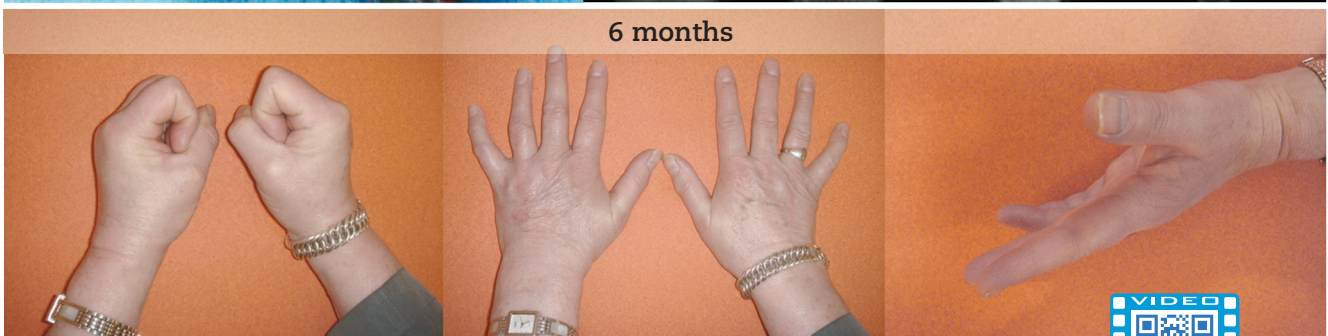

<http://www.arex.fr/QRc.php?c=84>

Création : e-moneaux / Réf. 1144d.06 - © AREX® - 2019