

LIGAMENTOTAXOR

Clinical case, M. Schoofs, MD / Lille, France

Male - 30 years

Irreducible, one month old luxation of PIP joint, 5th digit of right hand

Seen September 9, 2009. Operated on September 12, 2009 with placement of LIGAMENTOTAXOR.

Removed on November 4, 2009.



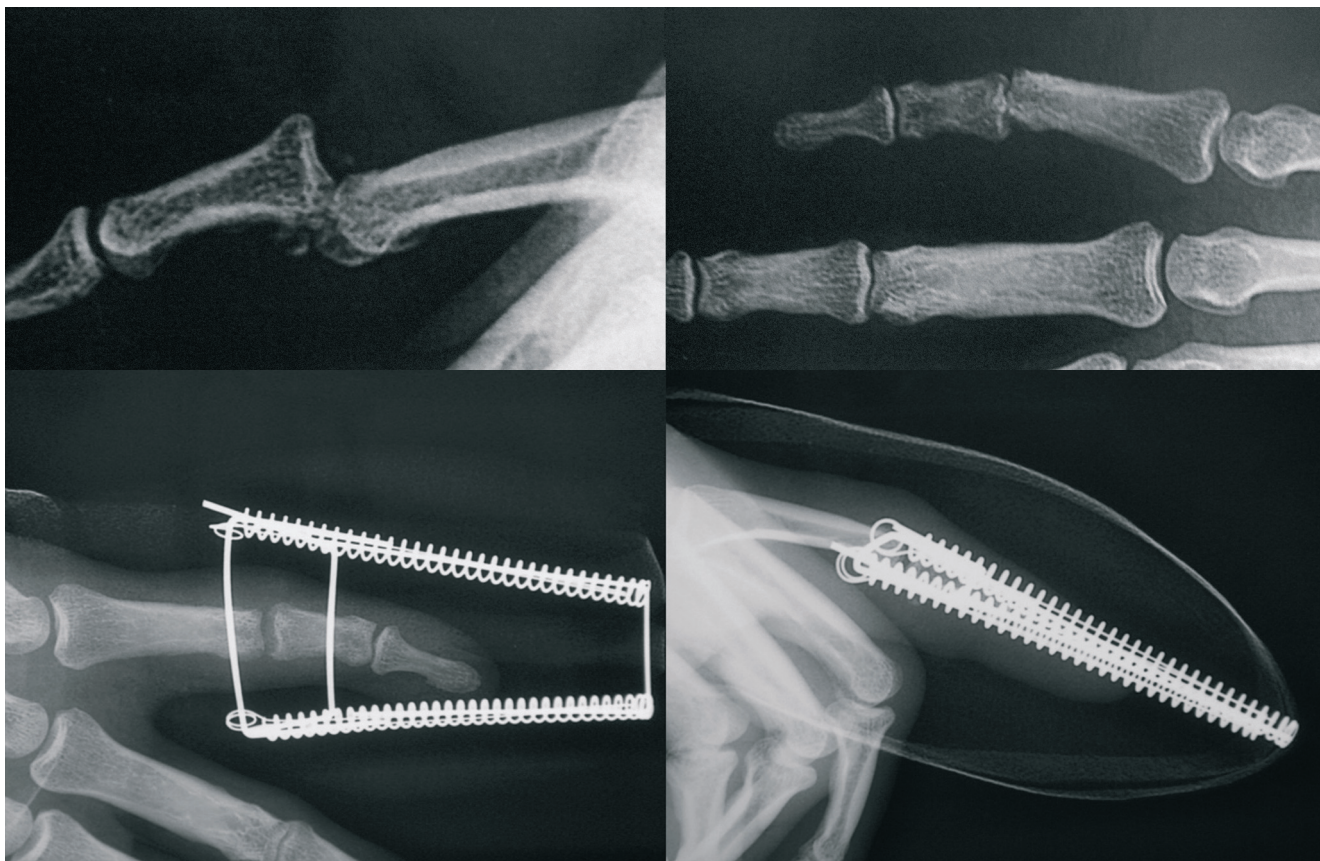

2 months



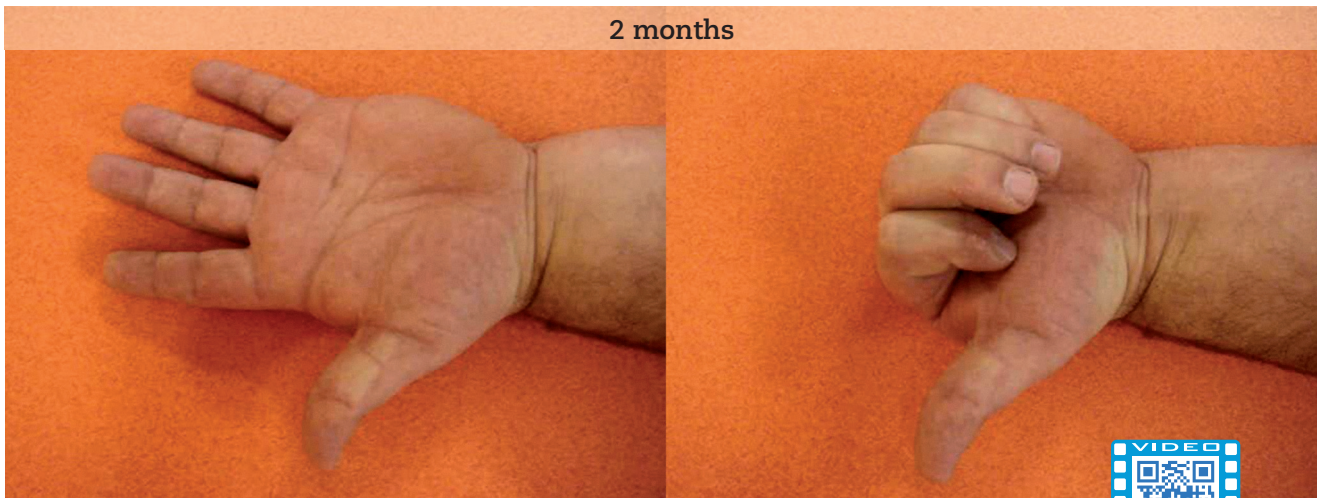

<http://www.arex.fr/QRc.php?c=85>

Création : e-montaux / Réf. 114 éd 06 - © AREX® - 2019